

152057



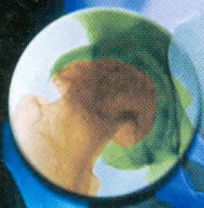

RADIOLOGIC **Differential** **Diagnosis**

SATISH K. BHARGAVA

Contents

1. Chest

- | | | |
|-------|--|----|
| 1.1. | Lesions of Thoracic Inlet | 1 |
| | <i>Satish K Bhargava, Rajeev Chaturvedi</i> | |
| 1.2. | Mediastinal Masses | 15 |
| | <i>Satish K Bhargava, Nidhi Bhargava</i> | |
| 1.3. | Superior Mediastinal Masses | 25 |
| | <i>Shuchi Bhatt, Sapna Maheshwari (Somani)</i> | |
| 1.4. | Anterior Mediastinal Mass | 32 |
| | <i>Shuchi Bhatt, Parul Garg</i> | |
| 1.5. | Middle Mediastinal Masses | 38 |
| | <i>Gopesh Mehrotra, Pardeep Kumar</i> | |
| 1.6. | Posterior Mediastinal Masses | 45 |
| | <i>Pushpender Gupta, Satish K Bhargava</i> | |
| 1.7. | Chest Wall Abnormalities | 51 |
| | <i>Shashank Jain, Vinita Rathi</i> | |
| 1.8. | Superior Rib Notching | 55 |
| | <i>Shuchi Bhatt, Pardeep Kumar</i> | |
| 1.9. | Inferior Rib Notching | 60 |
| | <i>Nidhi Bhargava, Satish K Bhargava</i> | |
| 1.10. | Elevation of Diaphragm | 62 |
| | <i>Nidhi Bhargava, Shuchi Bhatt</i> | |
| 1.11. | Pneumomediastinum | 64 |
| | <i>Nidhi Bhargava, Satish K Bhargava</i> | |
| 1.12. | Lung Tumors | 66 |
| | <i>Satish K Bhargava, Nidhi Bhargava</i> | |
| 1.13. | Hilar Enlargement | 70 |
| | <i>Nidhi Bhargava, Satish K Bhargava</i> | |

1.14.	Calcification on Chest Radiograph	72
	<i>Nidhi Bhargava, Satish K Bhargava</i>	
1.15.	Air-Fluid Levels on Chest X-ray	74
	<i>Nidhi Bhargava, Satish K Bhargava</i>	
1.16A	Cavitating Pulmonary Lesions	74
	<i>Nidhi Bhargava, Satish K Bhargava</i>	
1.16B	Mass within Cavity	75
	<i>Nidhi Bhargava, Satish K Bhargava</i>	
1.17.	Cavitating Pulmonary Lesions	76
	<i>Pardeep Kumar, Satish K Bhargava</i>	
1.18A	Lucent Lung Lesions	83
	<i>Nidhi Bhargava, Satish K Bhargava</i>	
1.18B	Solitary Pulmonary Nodule	85
	<i>Nidhi Bhargava, Shuchi Bhatt</i>	
1.19.	Solitary Pulmonary Nodule	86
	<i>Rajeev Chaturvedi, Satish K Bhargava</i>	
1.20.	Pulmonary Edema on the Opposite Side to a Preexisting Abnormality	99
	<i>Nidhi Bhargava</i>	
1.21A	Miliary Shadowing	106
	<i>Parul Garg, Satish K Bhargava</i>	
1.21B	Miliary Shadowing (0.5 to 2 mm)	111
	<i>Nidhi Bhargava, Gopesh Mehrotra</i>	
1.22.	Multiple Pin Point Opacities	113
	<i>Nidhi Bhargava, Shuchi Bhatt</i>	
1.23.	Complete Opaque Hemithorax	113
	<i>Nidhi Bhargava, Vinita Rathi</i>	
1.24.	Opaque Hemithorax	114
	<i>Satish K Bhargava, Pushpender Gupta</i>	
1.25.	Hypertransradiant Lung Field	120
	<i>Satish K Bhargava, Anubhav Sarikwal</i>	
1.26.	Hypertranslucent Lung Field	128
	<i>Nidhi Bhargava</i>	

1.27A	Honeycomb Lung	129
	<i>Nidhi Bhargava</i>	
1.27B	Honeycomb Lung	132
	<i>Vinita Rathi, Sarika Jain</i>	
1.28.	Pleural Diseases	137
	<i>Sapna Maheshwari (Somani), Gopesh Mehrotra</i>	
1.29.	Pleural Fluid	144
	<i>Shuchi Bhatt, Nidhi Bhargava</i>	
1.30.	Pleural Tumors	146
	<i>Nidhi Bhargava</i>	
1.31.	Pleural Calcification	147
	<i>Rajeev Chaturvedi, Satish K Bhargava</i>	
1.32.	High Resolution CT—Pattern of Parenchymal Disease	149
	<i>Nidhi Bhargava, Satish K Bhargava</i>	
1.33.	Cardiophrenic Angle Mass	150
	<i>Satish K Bhargava, Pardeep Kumar</i>	

2. Breast—Mammographic Differential Diagnosis

Satish K Bhargava, Pushpender Gupta

2.1.	Circumscribed Radiolucent Lesion	155
------	---	-----

3. Cardiovascular System

3.1.	D/D of Cardiovascular Disorders	177
	<i>Satish K Bhargava, Parul Garg</i>	
3.2.	Invisible Main Pulmonary Artery	178
	<i>Satish K Bhargava, Parul Garg</i>	
3.3.	Pulmonary Arterial Hypertension	180
	<i>Satish K Bhargava, Parul Garg</i>	
3.4.	Enlarged Left Ventricle (ELV)	182
	<i>Satish K Bhargava, Parul Garg</i>	
3.5.	Enlarged Left Atrium	185
	<i>Satish K Bhargava, Parul Garg</i>	

3.6.	Dilatation of Pulmonary Trunk	188
	<i>Satish K Bhargava, Parul Garg</i>	
3.7.	Enlargement Aorta	191
	<i>Parul Garg, Satish K Bhargava</i>	
3.8.	Small Aorta	193
	<i>Parul Garg, Satish K Bhargava</i>	
3.9.	Enlarged Right Atrium	195
	<i>Parul Garg, Satish K Bhargava</i>	
3.10.	Enlarged Right Ventricle	196
	<i>Parul Garg, Satish K Bhargava</i>	
3.11.	Right Aortic Arch	199
	<i>Parul Garg, Satish K Bhargava</i>	
3.12.	Pulmonary Venous Hypertension	201
	<i>Parul Garg, Satish K Bhargava</i>	
3.13.	Enlarged Superior Vena Cava	204
	<i>Parul Garg, Satish K Bhargava</i>	
3.14.	Cardiac Calcifications	204
	<i>Parul Garg, Satish K Bhargava</i>	
3.15.	Cardiac Valve Calcifications	205
	<i>Parul Garg, Satish K Bhargava</i>	
3.16.	Situs	206
	<i>Parul Garg, Satish K Bhargava</i>	
3.17.	Cyanotic Heart Disease	207
	<i>Parul Garg, Satish K Bhargava</i>	

4. Soft Tissue Lesions

Parul Garg, Satish K Bhargava, Shuchi Bhatt

4.1.	D/D of Soft Tissue Lesions	209
4.2.	Soft Tissue Ossification	211
4.3.	Linear Calcification of Soft Tissues	214
4.4.	Parasitic Calcification	215
4.5.	Areas of Decreased Density	216
4.6.	Periarticular Soft Tissue Calcification	217

-
- 4.7. Generalized Calcinosis 217
4.8. Sheet Like Calcification in Soft Tissue 221

5. Abdomen, Gastrointestinal Tract and Hepatobiliary System

- 5.1. Dilated Esophagus 222
Satish K Bhargava, Rajeev Chaturvedi
- 5.2. Esophageal Carcinoma 229
Rajeev Chaturvedi, Satish K Bhargava
- 5.3. Thickened Mucosal Folds Esophagus and Stomach 235
Ashish Verma, Shuchi Bhatt
- 5.4. Thickened Gastric Folds 256
Rajul Rastogi, Satish K Bhargava
- 5.5. Thickened Duodenal Folds 258
Rajul Rastogi, Satish K Bhargava
- 5.6. Massively Dilated Stomach 260
Satish K Bhargava, Rajul Rastogi
- 5.7. Target Lesions in Stomach on Barium Studies 261
Satish K Bhargava, Rajul Rastogi
- 5.8. Gas in Gastric Wall 263
Satish K Bhargava, Rajul Rastogi
- 5.9. Cobblestone Duodenal Cap on Barium Study 264
Satish K Bhargava, Rajul Rastogi
- 5.10. Dilated Duodenum/Obstruction of Duodenum 265
Rajul Rastogi, Satish K Bhargava
- 5.11. Dilated Small Bowel/Jejunal and Ileal Obstruction 266
Rajul Rastogi, Shuchi Bhatt

5.12. Strictures Small Bowel	268
<i>Rajul Rastogi, Gopesh Mehrotra</i>	
5.13. Small Intestinal Strictures	269
<i>Anubhav Sarikwal, Gopesh Mehrotra</i>	
5.14. Thickened Folds in Small Bowel	275
<i>Rajul Rastogi, Shuchi Bhatt</i>	
5.15. Thickened Small Bowel Folds with Gastric Abnormality	277
<i>Rajul Rastogi, Satish K Bhargava</i>	
5.16. Nodular Appearance of Small Bowel	278
<i>Rajul Rastogi, Satish K Bhargava</i>	
5.17. Malabsorption	279
<i>Satish K Bhargava, Rajul Rastogi</i>	
5.18. Malabsorption	279
<i>Pushpender Gupta, Shuchi Bhatt</i>	
5.19. Protein Losing Enteropathy	292
<i>Satish K Bhargava, Rajul Rastogi</i>	
5.20. Pathologic Lesions in Terminalileum	293
<i>Satish K Bhargava, Rajul Rastogi</i>	
5.21. Colonic Polyps	295
<i>Satish K Bhargava, Rajul Rastogi</i>	
5.22. Colonic Polyps	298
<i>Gaurav Luthra, Gopesh Mehrotra</i>	
5.23. Colonic Strictures/Narrowing	302
<i>Rajul Rastogi, Satish K Bhargava</i>	
5.24. Pneumatosis Intestinalis	304
<i>Rajul Rastogi, Satish K Bhargava</i>	
5.25. Megacolon in Adults	305
<i>Rajul Rastogi, Satish K Bhargava</i>	
5.26. Thumb Printing in Colon	306
<i>Rajul Rastogi, Satish K Bhargava</i>	
5.27. Aphthous Ulcers	307
<i>Rajul Rastogi, Satish K Bhargava</i>	

5.28.	Anterior Indentation of Rectosigmoid Junction	308
	<i>Rajul Rastogi, Satish K Bhargava</i>	
5.29.	Widening/Enlargement of Presacral/Retrorectal Space	309
	<i>Rajul Rastogi, Satish K Bhargava</i>	
5.30.	Cystic Mesenteric Masses	310
	<i>Rajul Rastogi, Satish K Bhargava</i>	
5.31.	Nonvisualization of Gall Bladder on US	311
	<i>Rajul Rastogi, Sumeet Bhargava</i>	
5.32.	Gas in Biliary Tree	312
	<i>Rajul Rastogi, Satish K Bhargava</i>	
5.33.	Gas in Portal Venous	313
	<i>Rajul Rastogi, Satish K Bhargava</i>	
5.34.	Diffuse Hepatomegaly	314
	<i>Rajul Rastogi, Satish K Bhargava</i>	
5.35.	Hepatic Calcification	315
	<i>Rajul Rastogi, Satish K Bhargava</i>	
5.36.	Primary Hepatic Masses	317
	<i>Rajul Rastogi, Satish K Bhargava</i>	
5.37.	Neonatal Obstructive Jaundice	318
	<i>Rajul Rastogi, Satish K Bhargava</i>	
5.38.	Fetal/Neonatal Hepatic Calcification	320
	<i>Rajul Rastogi, Satish K Bhargava</i>	
5.39.	Diffuse Hypoechoic Liver	321
	<i>Rajul Rastogi, Satish K Bhargava</i>	
5.40.	Diffuse Hyperechoic Liver (Bright Liver)	321
	<i>Rajul Rastogi, Satish K Bhargava</i>	
5.41.	Focal Hyperechoic Hepatic Lesions	322
	<i>Rajul Rastogi, Satish K Bhargava</i>	
5.42.	Focal Hypoechoic Hepatic Lesions	322
	<i>Satish K Bhargava, Rajul Rastogi</i>	

- 5.43. Periportal Hyperechogenicity** 323
Satish K Bhargava, Rajul Rastogi
- 5.44. Thickened Gall Bladder Wall** 323
Satish K Bhargava, Rajul Rastogi
- 5.45. Focal Hypodense Lesion on NECT Liver** 324
Satish K Bhargava, Rajul Rastogi
- 5.46. Hyperperfusion Abnormalities of Liver** 325
Satish K Bhargava, Rajul Rastogi
- 5.47. Hepatic Tumors with Vascular Scar** 326
Satish K Bhargava, Rajul Rastogi
- 5.48. Diffuse Hypodense Liver on NECT** 326
Satish K Bhargava, Rajul Rastogi
- 5.49. Splenomegaly** 327
Sumeet Bhargava
- 5.50. Splenic Calcification** 328
Rajul Rastogi, Satish K Bhargava
- 5.51. Hyperechoic Splenic Lesions** 329
Rajul Rastogi, Satish K Bhargava
- 5.52. Focal Hypoattenuating Lesions in Spleen** 329
Rajul Rastogi, Satish K Bhargava
- 5.53. Pancreatic Calcification** 330
Rajul Rastogi, Satish K Bhargava
- 5.54. Pancreatic Masses** 331
Gopesh Mehrotra, Pushpender Gupta, Pardeep Kumar, Puneet Singh Kocher
- 5.55. Focal Pancreatic Masses** 338
Rajul Rastogi, Satish K Bhargava
- 5.56. Adrenal Mass** 339
Rajul Rastogi, Satish K Bhargava
- 5.57. Adrenal Calcification** 340
Rajul Rastogi, Satish K Bhargava

5.58.	Extraluminal Intra-abdominal Gas	342
	<i>Rajul Rastogi, Satish K Bhargava</i>	
5.59.	Pneumoperitoneum	343
	<i>Anubhav Sarikwal, Shuchi Bhatt</i>	
5.60.	Pneumoperitoneum	346
	<i>Rajul Rastogi, Satish K Bhargava</i>	
5.61.	Gasless Abdomen	347
	<i>Rajul Rastogi, Satish K Bhargava</i>	
5.62.	Ascites	349
	<i>Rajul Rastogi, Satish K Bhargava</i>	
5.63.	Abdominal Mass in Neonates	352
	<i>Rajul Rastogi</i>	
5.64.	Abdominal Mass in Child	353
	<i>Satish K Bhargava, Rajul Rastogi</i>	
5.65.	Intestinal Obstruction in Neonates	356
	<i>Rajul Rastogi, Satish K Bhargava</i>	
5.66.	Abnormalities of Bowel Rotation	357
	<i>Rajul Rastogi, Satish K Bhargava</i>	
5.67.	Intra-abdominal Calcification in Neonates	358
	<i>Rajul Rastogi, Satish K Bhargava</i>	
5.68.	Hematemesis	358
	<i>Satish K Bhargava, Rajul Rastogi</i>	
5.69.	Dysphagia in Adults	359
	<i>Satish K Bhargava, Rajul Rastogi</i>	
5.70.	Neonatal Dysphagia	362
	<i>Satish K Bhargava, Rajul Rastogi</i>	
5.71.	Pharyngeal/Esophageal Diverticula	363
	<i>Satish K Bhargava, Rajul Rastogi</i>	
5.72.	Esophagitis/Esophageal Ulcers	365
	<i>Rajul Rastogi, Satish K Bhargava</i>	
5.73.	Esophageal Strictures	369
	<i>Satish K Bhargava, Rajul Rastogi</i>	

- | | | |
|-------|---|-----|
| 5.74. | Tertiary Contractions in Esophagus | 371 |
| | <i>Rajul Rastogi, Satish K Bhargava</i> | |
| 5.75. | Gastric Masses with Filling Defects | 372 |
| | <i>Satish K Bhargava, Rajul Rastogi</i> | |
| 5.76. | Linitis Plastica | 376 |
| | <i>Anubhav Sarikwal, Gopesh Mehrotra</i> | |
| 5.77. | Linitis Plastica | 380 |
| | <i>Rajul Rastogi, Shuchi Bhatt</i> | |
| 5.78. | Gastrocolic Fistula | 381 |
| | <i>Rajul Rastogi, Satish K Bhargava</i> | |
| 5.79. | Retroperitoneal Fibrosis | 381 |
| | <i>Sapna Maheshwari (Somani),
Shuchi Bhatt, Satish K Bhargava</i> | |
| 5.80. | Mass of Ilio-psoas Compartment | 386 |
| | <i>Satish K Bhargava, Ashish Verma</i> | |
| 5.81. | Anatomy of Liver, Bile Ducts, and
Pancreas | 390 |
| | <i>Sumeet Bhargava</i> | |
| 5.82. | Inflammatory Bowel Disease | 406 |
| | <i>Gopesh Mehrotra, Pushpender Gupta,
Shuchi Bhatt, Pardeep Kumar</i> | |

6. Skeletal System and Joints

- | | | |
|------|---|-----|
| 6.1. | Abnormal Skeletal Maturation | 418 |
| | <i>Satish K Bhargava, Rajul Rastogi</i> | |
| 6.2. | Short-limb Skeletal Dysplasia | 420 |
| | <i>Satish K Bhargava, Rajul Rastogi</i> | |
| 6.3. | Short Spine Skeletal Dysplasia | 423 |
| | <i>Satish K Bhargava, Rajul Rastogi</i> | |
| 6.4. | Lethal Neonatal Dysplasia | 424 |
| | <i>Satish K Bhargava, Rajul Rastogi</i> | |
| 6.5. | Dumb-bell Shaped Long Bones | 426 |
| | <i>Satish K Bhargava, Rajul Rastogi</i> | |

6.6. Mucopolysaccharidosis and Mucopolidosis	427
<i>Satish K Bhargava, Rajul Rastogi</i>	
6.7. Mucopolidosis	427
<i>Satish K Bhargava, Rajul Rastogi</i>	
6.8. Generalized Osteosclerosis	429
<i>Satish K Bhargava, Rajul Rastogi</i>	
6.9. Sclerotic Bone Lesions	433
<i>Satish K Bhargava, Rajul Rastogi</i>	
6.10. Bone Sclerosis Associated with Periosteal Reaction	437
<i>Satish K Bhargava, Rajul Rastogi</i>	
6.11. Solitary Sclerotic Lesions with Lucent Center	439
<i>Satish K Bhargava, Rajul Rastogi</i>	
6.12. Coarse Trabecular Pattern of Bone	439
<i>Satish K Bhargava, Rajul Rastogi</i>	
6.13. Relationship of Metastatic Lesions to the Primary Tumors	440
<i>Satish K Bhargava, Rajul Rastogi</i>	
6.14. Childhood Tumors Metastasizing to Bone	441
<i>Satish K Bhargava, Rajul Rastogi</i>	
6.15. Bubbly Bone Lesions	443
<i>Satish K Bhargava, Rajul Rastogi</i>	
6.16. Primary Bone Tumors—Clinical Features, Site of Predilection, Radiologic Presentation	446
<i>Satish K Bhargava, Rajul Rastogi</i>	
6.17. Radiological Characteristic of Benign and Malignant Bone Lesions	454
<i>Satish K Bhargava, Rajul Rastogi</i>	
6.18. Subarticular Bone Lesions	455
<i>Satish K Bhargava, Rajul Rastogi</i>	

6.19. Osteolytic Defect in the Medulla	462
<i>Satish K Bhargava, Rajul Rastogi</i>	
6.20. Lucent Bone Lesions Containing Bone/Calcium	464
<i>Satish K Bhargava, Rajul Rastogi</i>	
6.21. Common Lytic Bone Lesions	465
<i>Satish K Bhargava, Rajul Rastogi</i>	
6.22. Locations of Some Common Neoplasms/Lesions	466
<i>Satish K Bhargava, Rajul Rastogi</i>	
6.23. Septated Bone Lesions	467
<i>Satish K Bhargava, Rajul Rastogi</i>	
6.24. Moth-Eaten Bone	467
<i>Satish K Bhargava, Rajul Rastogi</i>	
6.25. Osteopenia	468
<i>Satish K Bhargava, Rajul Rastogi</i>	
6.26A. Periosteal Reaction—Types and Conditions	474
<i>Satish K Bhargava, Rajul Rastogi</i>	
6.26B. Periosteal Reaction	478
<i>Satish K Bhargava, Rajul Rastogi</i>	
6.27. Periosteal Reaction in Childhood	480
<i>Satish K Bhargava, Rajul Rastogi</i>	
6.28. Hypertrophic Osteoarthropathy	486
<i>Satish K Bhargava, Rajul Rastogi</i>	
6.29. D/D of Skeletal Lesions in Nonaccidental Injury	488
<i>Satish K Bhargava, Rajul Rastogi</i>	
6.30. Bone Dysplasias Associated with Multiple Fractures	489
<i>Satish K Bhargava, Rajul Rastogi</i>	
6.31. Excessive Callus Formation	489
<i>Rajul Rastogi, Satish K Bhargava</i>	

6.32. Bone within Bone Appearance	490
<i>Rajul Rastogi, Satish K Bhargava</i>	
6.33. Fatigue Fractures	490
<i>Rajul Rastogi, Satish K Bhargava</i>	
6.34. Pseudoarthrosis	492
<i>Rajul Rastogi, Satish K Bhargava</i>	
6.35. Irregular/Stippled Epiphysis	492
<i>Rajul Rastogi, Satish K Bhargava</i>	
6.36. Avascular Necrosis/Osteonecrosis/ Aseptic Necrosis	494
<i>Rajul Rastogi, Satish K Bhargava</i>	
6.37. Solitary Radiolucent Metaphyseal Bands	496
<i>Rajul Rastogi, Satish K Bhargava</i>	
6.38. Solitary Dense Metaphyseal Bands	496
<i>Rajul Rastogi, Satish K Bhargava</i>	
6.39. Alternating Radiolucent/Dense Metaphyseal Bands	497
<i>Rajul Rastogi, Satish K Bhargava</i>	
6.40. Dense Vertical Metaphyseal Lines	497
<i>Rajul Rastogi, Satish K Bhargava</i>	
6.41. Frayed Metaphysis	498
<i>Rajul Rastogi</i>	
6.42. Cupping Metaphysis	498
<i>Rajul Rastogi, Satish K Bhargava</i>	
6.43. Erlenmeyer Flask Deformity	498
<i>Rajul Rastogi, Satish K Bhargava</i>	
6.44. Erosion of Medial Metaphyses of Proximal Humerus	499
<i>Rajul Rastogi, Satish K Bhargava</i>	
6.45. Abnormality Related to Clavicles	500
<i>Rajul Rastogi, Satish K Bhargava</i>	

6.46. Rib Lesions	501
<i>Rajul Rastogi, Satish K Bhargava</i>	
6.47. Rib Notching	502
<i>Rajul Rastogi, Satish K Bhargava</i>	
6.48. Abnormal Shape, Size and Density of Ribs	503
<i>Rajul Rastogi, Satish K Bhargava</i>	
6.49. Madelung Deformity	504
<i>Rajul Rastogi, Satish K Bhargava</i>	
6.50. Carpal Fusions	505
<i>Rajul Rastogi, Satish K Bhargava</i>	
6.51. Abnormal Digits	506
<i>Rajul Rastogi, Satish K Bhargava</i>	
6.52. Abnormal Thumb	507
<i>Rajul Rastogi, Satish K Bhargava</i>	
6.53. Lytic Lesions in Digits	508
<i>Rajul Rastogi, Satish K Bhargava</i>	
6.54. Acro-Osteal Changes	509
<i>Rajul Rastogi, Satish K Bhargava</i>	
6.55. Monoarthritis	512
<i>Rajul Rastogi, Satish K Bhargava</i>	
6.56. Arthritis with Periostitis	513
<i>Rajul Rastogi, Satish K Bhargava</i>	
6.57. Arthritis with Demineralization	513
<i>Rajul Rastogi, Satish K Bhargava</i>	
6.58. Arthritis without Demineralization	513
<i>Rajul Rastogi, Satish K Bhargava</i>	
6.59. Arthritis with Preserved/Widened Joint Space	514
<i>Rajul Rastogi, Satish K Bhargava</i>	
6.60. Enlarged Femoral Intercondylar Notch	515
<i>Rajul Rastogi, Satish K Bhargava</i>	

-
- | | | |
|--------------|--|------------|
| 6.61. | Plantar Calcaneal Spur | 516 |
| | <i>Rajul Rastogi, Satish K Bhargava</i> | |
| 6.62. | Chondrocalcinosis | 516 |
| | <i>Rajul Rastogi, Satish K Bhargava</i> | |
| 6.63. | Ankylosis of Interphalangeal Joints | 517 |
| | <i>Rajul Rastogi, Satish K Bhargava</i> | |
| 6.64. | Enthesiopathy | 517 |
| | <i>Rajul Rastogi, Satish K Bhargava</i> | |
| 6.65. | Sacroiliitis | 518 |
| | <i>Rajul Rastogi, Satish K Bhargava</i> | |
| 6.66. | Protrusio Acetabuli | 519 |
| | <i>Rajul Rastogi, Satish K Bhargava</i> | |
| 6.67. | Widening of Symphysis Pubis | 520 |
| | <i>Rajul Rastogi, Satish K Bhargava</i> | |
| 6.68. | Fusion of Symphysis Pubis | 521 |
| | <i>Rajul Rastogi, Satish K Bhargava</i> | |
| 6.69. | Radiographic Findings in Degenerative,
Inflammatory and Neuropathic
Arthritis | 522 |
| | <i>Rajul Rastogi, Satish K Bhargava</i> | |
| 6.70. | Comparative Features of Seronegative
Spondyloarthritides | 523 |
| | <i>Rajul Rastogi, Satish K Bhargava</i> | |
| 6.71. | Dwarfism | 524 |
| | <i>Parul Garg, Satish K Bhargava</i> | |
| 6.72. | Sclerotic Lesions of Bone | 531 |
| | <i>Ashish Verma</i> | |
| 6.73. | Lytic Lesion in Bone | 543 |
| | <i>Sapna Maheshwari (Somani), Shuchi Bhatt</i> | |
| 6.74. | Generalized Osteoporosis | 552 |
| | <i>Parul Garg, Satish K Bhargava</i> | |
| 6.75. | Solitary Dense Vertebra | 561 |
| | <i>Pushpender Gupta, Gopesh Mehrotra</i> | |

- 6.76. Acro-Osteolysis** 564
Vinita Rathi, Sarika Jain
- 6.77. Sacroiliitis** 570
*Gopesh Mehrotra,
Sapna Maheshwari (Somani)*
- 6.78. Bone Cyst** 576
Satish K Bhargava, Anubhav Sarikwal

7. Urogenital System

- 7.1. Neonatal and Adult Kidney—
Differences** 594
Sumeet Bhargava, Satish K Bhargava
- 7.2. Smooth, Small Kidneys** 594
Rajul Rastogi, Satish K Bhargava
- 7.3. Small, Smooth Kidneys** 601
Shuchi Bhatt, Ashish Verma
- 7.4. Small Irregular Kidneys** 605
Satish K Bhargava, Rajul Rastogi
- 7.5. Large Smooth Kidneys** 610
Gopesh Mehrotra, Rajeev Chaturvedi
- 7.6. Bilateral Large Smooth Kidneys** 616
Rajeev Chaturvedi, Satish K Bhargava
- 7.7. Nonvisualization of a Kidney During
Excretion Urography** 626
Sarika Jain
- 7.8. Dilated Calyx and Dilated Ureter** 631
Pardeep Kumar, Shuchi Bhatt
- 7.9. Gas in Urinary Tract** 641
Parul Garg, Gopesh Mehrotra
- 7.10. Loss of Renal Outline on Plain Film** 644
Satish K Bhargava, Parul Garg
- 7.11. Renovascular Hypertension** 648
Sarika Jain, Gopesh Mehrotra

7.12. Renal Calcification	653
<i>Satish K Bhargava, Parul Garg</i>	
7.13. Renal Mass	659
<i>Satish K Bhargava, Pushpender Gupta</i>	
7.14. Cystic Diseases of Kidney	675
<i>Gaurav Luthra, Satish K Bhargava</i>	
7.15. Carcinoma of Bladder	686
<i>Rajul Rastogi, Satish K Bhargava</i>	
7.16. Bladder Outflow Obstruction	690
<i>Rajeev Chaturvedi, Shuchi Bhatt</i>	
7.17. Testicular Tumors	701
<i>Rajeev Chaturvedi, Gopesh Mehrotra</i>	
7.18. Seminal Vesicle Calcification	708
<i>Anubhav Sarikwal, Satish K Bhargava</i>	
7.19. D/D of Abnormal Nephrogram	711
<i>Mamta Motla, Shuchi Bhatt</i>	
7.20. Filling Defect in the Bladder	712
<i>Mamta Motla, Satish K Bhargava</i>	
7.21. Carcinoma Prostate	713
<i>Satish K Bhargava, Anubhav Sarikwal</i>	
7.22. The Prostate	724
<i>Ruchi Rastogi, Shuchi Bhatt</i>	
7.23. D/D of Adrenal Mass	735
<i>Parul Garg, Satish K Bhargava</i>	
7.24. Painless Hematuria	741
<i>Satish K Bhargava, Ashish Verma</i>	

8. Head, Neck and Spine

8.1. Lucency in the Skull Vault—without Sclerosis	749
<i>Sapna Maheshwari (Somani)</i>	
<i>Satish K Bhargava</i>	

- 8.2. **Lucency in the Skull Vault— with Surrounding Sclerosis** 754
*Sapna Maheshwari (Somani),
Satish K Bhargava*
- 8.3. **Thickening of the Skull Vault** 756
Vinita Rathi, Sarika Jain
- 8.4. **Generalized Increase in Density of Skull Vault** 760
*Sapna Maheshwari (Somani),
Satish K Bhargava*
- 8.5. **Localized Increase in Density of Skull Vault** 765
*Sapna Maheshwari (Somani),
Satish K Bhargava*
- 8.6. **Destruction of Petrous Bone (Apex)** 768
*Sapna Maheshwari (Somani),
Satish K Bhargava*
- 8.7. **Basilar Invagination** 771
*Sapna Maheshwari (Somani),
Satish K Bhargava*
- 8.8. **Hair on End Skull Vault** 774
*Sapna Maheshwari (Somani),
Satish K Bhargava*
- 8.9. **Multiple Wormian Bones** 778
*Sapna Maheshwari (Somani),
Satish K Bhargava*
- 8.10. **Posterior Fossa Cyst and Cyst Like Masses** 782
*Sapna Maheshwari (Somani),
Satish K Bhargava*
- 8.11. **Enlarged Sylvian Fissure/Middle Cranial Fossa of CSF Density** 785
*Sapna Maheshwari (Somani),
Satish K Bhargava*

-
- | | | |
|--------------|---|------------|
| 8.12. | Skull Base and Cavernous Sinus | 788 |
| | <i>Sapna Maheshwari (Somani),
Satish K Bhargava</i> | |
| 8.13. | Central Skull Base Lesions | 792 |
| | <i>Sapna Maheshwari (Somani),
Satish K Bhargava</i> | |
| 8.14. | Cerebellopontine Angle Masses | 794 |
| | <i>Sapna Maheshwari (Somani),
Satish K Bhargava</i> | |
| 8.15. | Major Apertures of the Skull Base | 801 |
| | <i>Sumeet Bhargava, Satish K Bhargava</i> | |
| 8.16. | D/D Suprasellar Masses | 803 |
| | <i>Satish K Bhargava,
Sapna Maheshwari (Somani)</i> | |
| 8.17. | Sellar and Suprasellar Masses | 810 |
| | <i>Satish K Bhargava,
Sapna Maheshwari (Somani)</i> | |
| 8.18. | Expanded Pituitary Fossa | 819 |
| | <i>Satish K Bhargava,
Sapna Maheshwari (Somani)</i> | |
| 8.19. | Ring Enhancing Lesion on CECT | 824 |
| | <i>Satish K Bhargava,
Sapna Maheshwari (Somani)</i> | |
| 8.20. | Superior Orbital Fissure Enlargement | 828 |
| | <i>Satish K Bhargava,
Sapna Maheshwari (Somani)</i> | |
| 8.21. | Temporal Bone Sclerosis | 838 |
| | <i>Satish K Bhargava,
Sapna Maheshwari (Somani)</i> | |
| 8.22. | IV Disc Space Calcification | 844 |
| | <i>Satish K Bhargava,
Sapna Maheshwari (Somani)</i> | |

8.23. Ivory Vertebral Body	847
<i>Satish K Bhargava,</i> <i>Sapna Maheshwari (Somani)</i>	
8.24. Atlanto Axial Subluxation	850
<i>Satish K Bhargava,</i> <i>Sapna Maheshwari (Somani)</i>	
8.25. Posterior Scalloping of Vertebral Body	851
<i>Satish K Bhargava,</i> <i>Sapna Maheshwari (Somani)</i>	
8.26. Anterior Scalloping of Vertebral Body	854
<i>Satish K Bhargava,</i> <i>Sapna Maheshwari (Somani)</i>	
8.27. Anterior Vertebral Body Beaks	857
<i>Satish K Bhargava,</i> <i>Sapna Maheshwari (Somani)</i>	
8.28. Block Vertebra	860
<i>Satish K Bhargava,</i> <i>Sapna Maheshwari (Somani)</i>	
8.29. Enlarged Vertebral Body	863
<i>Satish K Bhargava,</i> <i>Sapna Maheshwari (Somani)</i>	
8.30. Solitary Collapsed Vertebra	866
<i>Satish K Bhargava,</i> <i>Sapna Maheshwari (Somani)</i>	
8.31. Multiple Collapsed Vertebral	869
<i>Satish K Bhargava,</i> <i>Sapna Maheshwari (Somani)</i>	
8.32. Intra Spinal Mass	871
<i>Satish K Bhargava,</i> <i>Sapna Maheshwari (Somani)</i>	
8.33. D/D of Posterior Fossa Cysts	879
<i>Pardeep Kumar, Gopesh Mehrotra</i>	
8.34. Enlarged Optic Foramen	883
<i>Shashank Jain, Shuchi Bhatt</i>	

8.35.	Bare Orbit/Hypoplasia of Greater-Wing of Sphenoid	886
	<i>Sarika Jain, Gopesh Mehrotra</i>	
8.36.	Orbital Hyperostosis	890
	<i>Rajeev Chaturvedi, Satish K Bhargava</i>	
8.37.	Cephaloceles	894
	<i>Sarika Jain, Gopesh Mehrotra</i>	
8.38.	Pathological Intracranial Calcification	896
	<i>Sarika Jain</i>	
8.39.	J-Shaped Sella	905
	<i>Pardeep Kumar, Satish K Bhargava</i>	
8.40.	Cerebellar Malformations	908
	<i>Anubhav Sarikwal, Satish K Bhargava</i>	
8.41.	Demyelinating Disorders	912
	<i>Pushpender Gupta, Shuchi Bhatt</i>	
8.42.	Prevertebral Soft Tissue Thickening	928
	<i>Pardeep Kumar, Satish K Bhargava</i>	
8.43.	Nasopharyngeal Masses	933
	<i>Satish K Bhargava, Anubhav Sarikwal</i>	
8.44.	Laryngeal Masses	939
	<i>Rajul Rastogi, Satish K Bhargava</i>	
8.45.	Orbital Masses	943
	<i>Rajul Rastogi, Satish K Bhargava</i>	
8.46.	Intraorbital Calcifications	954
	<i>Satish K Bhargava, Rajeev Chaturvedi</i>	
8.47.	Inner Ear Masses	959
	<i>Satish K Bhargava, Ashish Verma, Shuchi Bhatt</i>	
8.48.	Middle Ear Masses	965
	<i>Rajul Rastogi, Satish K Bhargava</i>	
8.49.	External Acoustic Masses	970
	<i>Rajeev Chaturvedi, Satish K Bhargava</i>	
8.50.	Intramedullary Lesions	975
	<i>Satish K Bhargava, Pushpender Gupta</i>	

- 8.51. **Intradural Extramedullary Masses** 984
Rajul Rastogi, Gopesh Mehrotra
- 8.52. **Extradural Extramedullary Masses** 991
Pushpender Gupta, Satish K Bhargava
- 8.53. **D/D of Floating Teeth** 1000
Ashish Verma, Satish K Bhargava
- 8.54. **Cysts of Jaw** 1005
Sarika Jain, Vinita Rathi
- 8.55. **Loss of Lamina Dura of Teeth** 1010
Rajul Rastogi, Satish K Bhargava
- 8.56. **Opaque Maxillary Antrum** 1016
Rajul Rastogi, Gopesh Mehrotra
- 8.57. **Thyroid Lesions** 1019
Satish K Bhargava, Pushpender Gupta

9. Obstetrics and Gynecology

- 9.1. **D/D Between Blighted Ovum and Pseudogestation of Ectopic Pregnancy** 1038
OP Sharma
- 9.2. **D/D Between Ectopic Pregnancy, Abortion in Progress (Early Gestation) Nabothian Cysts** 1039
OP Sharma
- 9.3. **DD Between Partial Mole, IUFD with Hydropic Placental Degeneration, Twin Pregnancy (Mole and Fetus)** 1039
OP Sharma
- 9.4. **D/D between Pelvic Masses, Extruded Fetal Parts with Uterine Perforation; Ectopic Pregnancy (Postpartum/Intervention)** 1040
OP Sharma, Rajul Rastogi
- 9.5. **D/D of a Presacral Fetal Mass** 1041
OP Sharma, Rajul Rastogi
- 9.6. **Fetal Neck Masses** 1042
OP Sharma, Rajul Rastogi

9.7	D/D of Fetal Renal Cystic Diseases	1044
	<i>OP Sharma, Rajul Rastogi</i>	
9.8	D/D of Various Fetal Anterior Abdominal Wall Defects	1045
	<i>OP Sharma</i>	
9.9	D/D between Renal Cyst and Hydronephrosis	1047
	<i>OP Sharma, Rajul Rastogi</i>	
9.10	D/D of Cystic Adnexal Masses	1047
	<i>OP Sharma, Rajul Rastogi</i>	
9.11	D/D of Benign and Malignant Ovarian Masses	1048
	<i>OP Sharma</i>	
9.12	D/D of Cystic Abdominal Masses	1048
	<i>OP Sharma</i>	
9.13.	D/D of Non-Gynecological Pelvic Masses	1050
	<i>Ashish Verma, Satish K Bhargava</i>	
9.14	D/D of Non-Ovarian Adnexal Mass	1050
	<i>Ashish Verma, Satish K Bhargava</i>	
9.15	D/D of Ovarian Masses	1051
	<i>Ashish Verma, Satish K Bhargava</i>	
9.16	Sonographic Classification of Adnexal Masses	1056
	<i>Ashish Verma, Satish K Bhargava</i>	
9.17	Absent Intrauterine Pregnancy with Positive Pregnancy Test	1058
	<i>Ashish Verma, Satish K Bhargava, Rajul Rastogi</i>	
9.18	D/D of Thickened Placenta	1060
	<i>Ashish Verma, Satish K Bhargava Rajul Rastogi</i>	

9.19	Ultrasound Signs of Chromosomal Abnormality	1063
	<i>Ashish Verma, Satish K Bhargava, Rajul Rastogi</i>	
9.20.	D/D of Enlarged Uterus	1066
	<i>Ashish Verma, Satish K Bhargava, Rajul Rastogi</i>	
9.21	Cystic Structures in Fetal Abdomen	1067
	<i>Satish K Bhargava, Ashish Verma, Rajul Rastogi</i>	
9.22	D/D of Fetal Hydrops	1069
	<i>Satish K Bhargava, Ashish Verma Rajul Rastogi</i>	
9.23	D/D of Fetal Brain and Head Abnormalities	1072
	<i>Satish K Bhargava, Ashish Verma, Rajul Rastogi</i>	
9.24	D/D of Brain and Hand Abnormality	1075
	<i>Satish K Bhargava, Ashish Verma Rajul Rastogi</i>	
9.25	D/D of Thickened Endometrium	1076
	<i>Satish K Bhargava, Ashish Verma</i>	
9.26	USG Signs of Abortions	1078
	<i>Satish K Bhargava, Ashish Verma</i>	
9.27	D/D of Fetal Causes of Abnormality in Liquor Volume	1080
	<i>Satish K Bhargava, Ashish Verma</i>	
9.28	D/D of Gas in Genital Tract	1085
	<i>Satish K Bhargava, Ashish Verma</i>	
9.29	D/D of Fetal Intra-abdominal Calcification	1087
	<i>Satish K Bhargava, Ashish Verma</i>	
9.30	D/D of Fetal Thoracic Abnormalities	1090
	<i>Satish K Bhargava, Ashish Verma</i>	
	<i>Index</i>	1095