

151525



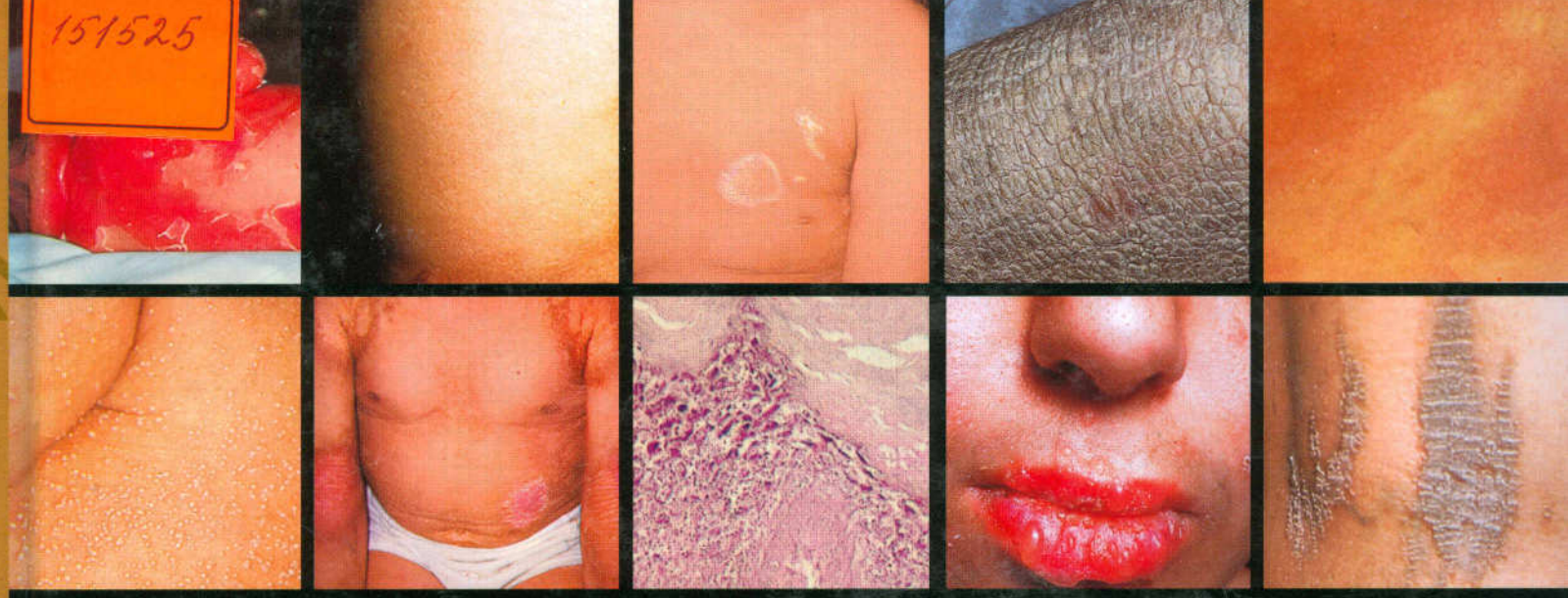

FOURTH EDITION

COLOR ATLAS of PEDIATRIC DERMATOLOGY

Samuel Weinberg • Neil S. Prose • Leonard Kristal



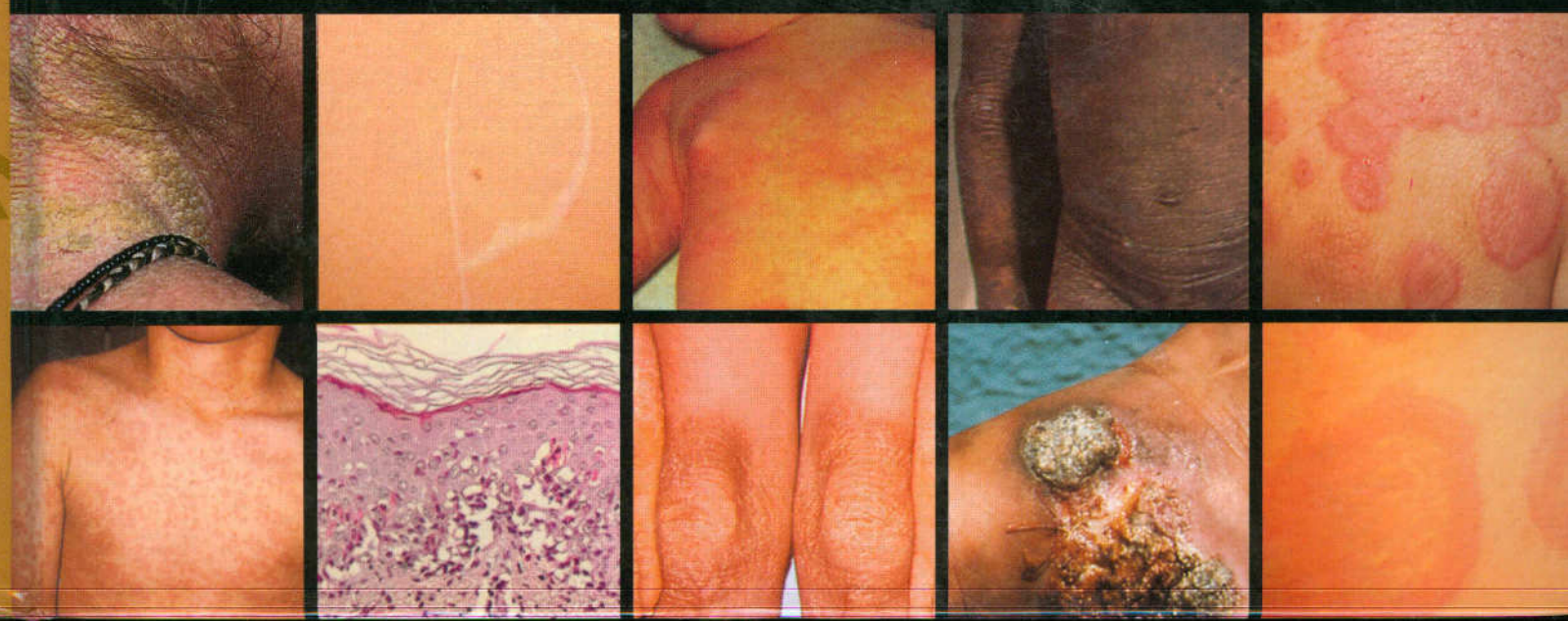

Contents

Credits for Photographs Page vi

Preface Page xvii

COLOR ATLAS:

Section 1 Benign Neonatal Dermatoses Page 1

Figures 1-1, 1-2 Erythema toxicum neonatorum
1-3-1-6 Transient neonatal pustular melanosis

Section 2 Milia, Miliaria, and Pustular and Acneiform Disorders Page 5

Figures 2-1, 2-2 Milia
2-3 Eosinophilic pustular folliculitis of infancy
2-4-2-6 Infantile acropustulosis
2-7 Miliaria crystallina
2-8 Miliaria rubra (prickly heat)
2-9 Miliaria pustulosa
2-10 Multiple sweat-gland abscesses (miliaria profunda)
2-11, 2-12 Fox-Fordyce disease (apocrine miliaria)
2-13, 2-14 Neonatal cephalic pustulosis
2-15, 2-16 Neonatal and infantile acne
2-17 Infantile cystic acne
2-18-2-21 Acne vulgaris
2-22, 2-23 Cystic acne
2-24 Acne conglobata
2-25, 2-26 Scarring following acne
2-27 Pyoderma faciale
2-28 Acne and precocious puberty from a pinealoma
2-29 Steroid acne (dexamethasone)
2-30-2-32 Hidradenitis suppurativa
2-33 Rosacea
2-34, 2-35 Periorificial dermatitis
2-36 Periorificial granulomatous dermatitis
2-37, 2-38 Dissecting cellulitis of the scalp

Section 3 Bacterial Infections Page 17

Figures 3-1, 3-2 Impetigo
3-3, 3-4 Bullous impetigo
3-5 Ecthyma
3-6 Staphylococcal pustulosis
3-7-3-9 Staphylococcal scalded skin syndrome
3-10 Impetiginization
3-11 Pyoderma complicating a thermal burn
3-12 Infectious eczematoid dermatitis
3-13 Chancriform pyoderma
3-14, 3-15 Folliculitis
3-16 Hot tub folliculitis
3-17, 3-18 Furuncle
3-19, 3-20 Streptococcal intertrigo
3-21-3-24 Scarlet fever
3-25 Facial cellulitis
3-26 Erysipelas
3-27 Perianal streptococcal disease
3-28 Blistering distal dactylitis
3-29 Invasive group A streptococcal disease

3-30	Actinomycosis
3-31, 3-32	Cat-scratch disease
3-33, 3-34	Erythrasma
3-35, 3-36	Verruga peruana (Carrión disease)
3-37	Pitted keratolysis

Section 4 Spirochetal, Protozoal, and Mycobacterial Diseases Page 29

Figures 4-1, 4-2	Congenital syphilis
4-3-4-5	Acquired syphilis
4-6	Yaws
4-7, 4-8	Erythema migrans (Lyme disease)
4-9, 4-10	Lepromatous leprosy
4-11, 4-12	Tuberculoid leprosy
4-13, 4-14	Dimorphous leprosy
4-15	Primary complex of tuberculosis in the skin
4-16	Lupus vulgaris
4-17	Tuberculosis cutis colliquativa (scrofuloderma)
4-18, 4-19	Tuberculosis cutis verrucosa
4-20	Lichen scrofulosorum
4-21	Papulonecrotic tuberculid
4-22-4-24	Infection with atypical mycobacteria
4-25, 4-26	Leishmaniasis
4-27	Amebiasis cutis

Section 5 Viral and Rickettsial Diseases Page 39

Figures 5-1-5-3	Molluscum contagiosum
5-4	Molluscum contagiosum dermatitis
5-5	Molluscum contagiosum id reaction
5-6, 5-7	Verruca vulgaris
5-8	Ring verruca
5-9	Verruca filiformis
5-10, 5-11	Verruca plantaris
5-12, 5-13	Condyloma acuminatum
5-14	Verruca plana
5-15	Epidermodysplasia verruciformis
5-16	Neonatal herpes simplex
5-17	Herpetic whitlow
5-18	Herpes simplex
5-19-5-21	Herpes simplex, recurrent
5-22	Herpes progenitalis
5-23, 5-24	Eczema herpeticum (Kaposi's varicelliform eruption)
5-25-5-28	Varicella
5-29	Congenital varicella syndrome
5-30, 5-31	Neonatal varicella
5-32, 5-33	Herpes zoster
5-34	Generalized herpes zoster
5-35	Herpes zoster, infantile
5-36-5-38	Hand-foot-mouth disease
5-39-5-41	Complications of vaccinia
5-42	Eczema vaccinatum
5-43, 5-44	Echovirus disease
5-45	Exanthem subitum (roseola)
5-46, 5-47	Unilateral laterothoracic exanthem
5-48, 5-49	Papular acrodermatitis of childhood (Gianotti-Crosti syndrome)
5-50	Cytomegalic inclusion disease
5-51	Congenital rubella
5-52, 5-53	Rubella
5-54-5-56	Measles
5-57	Atypical measles

5-58, 5-59	Rickettsialpox
5-60, 5-61	Rocky Mountain spotted fever
5-62-5-64	Erythema infectiosum (fifth disease)
5-65, 5-66	Papular purpuric sock and glove syndrome

Section 6 Fungal Infections Page 59

Figures 6-1-6-4	Tinea capitis
6-5	Kerion
6-6	Id reaction to tinea
6-7-6-9	Tinea corporis (faciei)
6-10-6-13	Tinea corporis
6-14	Neonatal tinea corporis
6-15	Tinea corporis-vesicular
6-16	Tinea corporis-Majocchi's granuloma
6-17	Tinea cruris
6-18-6-21	Tinea pedis
6-22, 6-23	Onychomycosis
6-24	Tinea manuum
6-25	Dermatophytids
6-26-6-29	Tinea versicolor
6-30	Tinea nigra
6-31	Tinea imbricata
6-32	Favus
6-33	Chromoblastomycosis
6-34	Coccidioidomycosis
6-35, 6-36	Sporotrichosis
6-37-6-39	Sporotrichosis
6-40-6-43	Candidiasis (moniliasis)
6-44-6-49	Chronic mucocutaneous candidiasis
6-50, 6-51	Congenital cutaneous candidiasis

Section 7 Bites and Infestations Page 75

Figures 7-1-7-6	Insect "bites"
7-7	Dermatitis caused by the common carpet beetle
7-8	Insect "bites"
7-9	Spider bites
7-10	Ticks
7-11	Tick "bite"
7-12	Tick bite granuloma
7-13-7-21	Scabies
7-22, 7-23	Pediculosis capitis
7-24	Pediculosis corporis
7-25	Pediculosis pubis
7-26	Maculae ceruleae
7-27, 7-28	Myiasis
7-29	Caterpillar dermatitis
7-30	Dermatitis caused by blister beetles
7-31	Seabather's eruption
7-32	Swimmer's itch
7-33	The sting of the Portuguese man-of-war
7-34	The effect of contact with a sea urchin
7-35, 7-36	Larva migrans (creeping eruption)
7-37, 7-38	Onchocerciasis
7-39, 7-40	Papular urticaria
7-41, 7-42	Prurigo mitis

Section 8 Allergic, Eczematous, Irritant, and Light-Related Dermatoses Page 87

Figures 8-1-8-12	Atopic dermatitis
8-13, 8-14	Juvenile plantar dermatitis

8-15	Frictional lichenoid dermatitis
8-16, 8-17	Pityriasis alba
8-18, 8-19	Pompholyx (dyshidrotic eczema)
8-20–8-23	Lichen striatus
8-24, 8-25	Allergic contact dermatitis (Poison ivy)
8-26–8-31	Allergic contact dermatitis
8-32–8-34	Nickel contact dermatitis
8-35, 8-36	Allergic contact dermatitis (Reaction to temporary tattoo)
8-37, 8-38	Cutaneous effects of primary irritation
8-39	Intertrigo
8-40	Irritant diaper dermatitis
8-41, 8-42	Erosive diaper dermatitis (dermatitis of Jacquet)
8-43, 8-44	Granuloma gluteale infantum
8-45	Pseudoverrucous papules and nodules
8-46–8-48	Keratosis pilaris
8-49	Keratosis pilaris rubra faciei
8-50	Xerosis
8-51	Naproxen-induced pseudoporphyria
8-52, 8-53	Polymorphous light eruption
8-54, 8-55	Photoallergic and phototoxic dermatitides
8-56, 8-57	Photodermatitis (berloque dermatitis)
8-58, 8-59	Phytophotodermatitis
8-60, 8-61	Hydroa vacciniforme
8-62, 8-63	Juvenile spring eruption

Section 9 Papulosquamous, Lichenoid, and Perforating Disorders Page 105

Figures 9-1–9-7	Seborrheic dermatitis
9-8	Tinea amiantacea
9-9–9-22	Psoriasis
9-23, 9-24	Palmoplantar pustulosis
9-25–9-28	Pityriasis rubra pilaris
9-29–9-32	Pityriasis rosea
9-33, 9-34	Pityriasis lichenoides chronica (guttate parapsoriasis)
9-35–9-38	Pityriasis lichenoides et varioliformis acuta (PLEVA, Mucha-Habermann disease)
9-39–9-46	Lichen planus
9-47	Actinic lichen planus
9-48, 9-49	Lichen planopilaris (follicular lichen planus)
9-50, 9-51	Lichen nitidus
9-52–9-54	Darier's disease (keratosis follicularis)
9-55	Infundibulofolliculitis
9-56, 9-57	Lichen spinulosus
9-58	Perforating folliculitis
9-59	Reactive perforating collagenosis
9-60–9-62	Follicular mucinosis (alopecia mucinosa)
9-63–9-66	Porokeratosis (porokeratosis of Mibelli)
9-67, 9-68	Elastosis perforans serpiginosa

Section 10 Nutritional and Metabolic Disorders Page 125

Figures 10-1–10-6	Acrodermatitis enteropathica
10-7, 10-8	Cutaneous expressions of kwashiorkor
10-9, 10-10	Cutaneous expressions of pellagra
10-11, 10-12	Cutaneous expressions of phenylketonuria
10-13, 10-14	Cutaneous expressions of erythropoietic protoporphyria
10-15, 10-16	Lipoid proteinosis (hyalinosis cutis et mucosae)
10-17	Lipoid proteinosis
10-18	Hurler's syndrome
10-19–10-23	Xanthomatosis
10-24, 10-25	Calcinosis cutis

Section 11 Genodermatoses Page 133

Figures 11-1–11-3	Pseudoxanthoma elasticum
11-4	Cutis laxa
11-5–11-10	Ehlers-Danlos syndrome
11-11–11-15	Focal dermal hypoplasia (Goltz syndrome)
11-16–11-20	Incontinentia pigmenti
11-21	Cutaneous expressions of Wiskott-Aldrich syndrome
11-22, 11-23	Cutaneous expressions of ataxia-telangiectasia
11-24	Bloom's syndrome
11-25	Poikiloderma congenitale (Rothmund-Thomson syndrome)
11-26, 11-27	Cutaneous expressions of Cockayne's syndrome
11-28, 11-29	Congenital ectodermal dysplasia
11-30	Hay-Well's syndrome (AEC)
11-31–11-34	Pachyonychia congenita
11-35–11-38	Dyskeratosis congenita
11-39–11-46	Neurofibromatosis (von Recklinghausen's disease)
11-47	Neurofibromatosis (Lisch nodule)
11-48	Mucosal neuroma syndrome
11-49–11-53	Tuberous sclerosis
11-54	Buschke-Ollendorf syndrome
11-55–11-57	Basal cell nevus syndrome
11-58–11-60	Xeroderma pigmentosum

Section 12 Ichthyoses and Disorders of Keratinization Page 151

Figures 12-1–12-3	Ichthyosis vulgaris
12-4–12-11	Bullous congenital ichthyosiform erythroderma (epidermolytic hyperkeratosis)
12-12, 12-13	Non-bullous congenital ichthyosiform erythroderma
12-14	Erythrokeratoderma variabilis
12-15–12-17	Progressive symmetric erythrokeratoderma
12-18	Harlequin fetus
12-19	Collodion baby
12-20–12-24	Lamellar ichthyosis
12-25, 12-26	Palmoplantar keratoderma
12-27–12-30	Netherton's syndrome
12-31, 12-32	Conradi's disease
12-33, 12-34	Sjögren-Larsson syndrome
12-35, 12-36	Recessive X-linked ichthyosis
12-37, 12-38	Linear epidermal nevus (systematized type)
12-39, 12-40	Linear epidermal nevus
12-41	Inflammatory linear verrucous epidermal nevus (ILVEN)
12-42–12-45	Acanthosis nigricans
12-46, 12-47	KID syndrome
12-48	Acrokeratosis verruciformis
12-49	Nevus comedonicus

Section 13 Urticarial, Purpuric, and Vascular Reactions Page 165

Figures 13-1, 13-2	Urticaria
13-3	Cholinergic urticaria
13-4, 13-5	Physical urticarias
13-6–13-10	Erythema multiforme
13-11, 13-12	Stevens-Johnson syndrome
13-13–13-15	Toxic epidermal necrolysis
13-16, 13-17	Erythema elevatum diutinum
13-18	Sweet's syndrome (acute febrile neutrophilic dermatosis)
13-19	Erythema annulare centrifugum
13-20	Twin-to-twin "transfusion"
13-21	Harlequin dyschromia
13-22, 13-23	Purpura
13-24, 13-25	Benign pigmented purpura

13-26–13-28	Traumatic purpura
13-29	Purpura fulminans
13-30–13-32	Henoch-Schönlein purpura
13-33, 13-34	Acute hemorrhagic edema of infancy
13-35	Idiopathic thrombocytopenic purpura
13-36	Aphthous stomatitis
13-37–13-39	Behçet's syndrome
13-40, 13-41	Erythema ab igne
Section 14 Bullous, Pustular, and Ulcerating Diseases Page 179	
Figures 14-1–14-3	Pemphigus vulgaris
14-4	Pemphigus vegetans
14-5–14-9	Pemphigus foliaceus
14-10, 14-11	Pemphigus erythematosis
14-12	Bullous pemphigoid
14-13, 14-14	Subcorneal pustulosis (Sneddon-Wilkinson disease)
14-15	Familial benign chronic pemphigus (Hailey-Hailey disease)
14-16, 14-17	Epidermolysis bullosa simplex
14-18	Recurrent epidermolysis bullosa of the hands and feet (Weber-Cockayne type)
14-19	Epidermolysis bullosa simplex, Dowling-Meara type
14-20–14-22	Epidermolysis bullosa, junctional
14-23–14-25	Epidermolysis bullosa dystrophica
14-26	Epidermolysis bullosa (albopapuloid of Pasini)
14-27	Epidermolysis bullosa dystrophica (dominant)
14-28–14-31	Chronic bullous dermatosis of childhood
14-32–14-34	Dermatitis herpetiformis
Section 15 Cutaneous Manifestations of Systemic Disease Page 191	
Figures 15-1–15-4	Systemic lupus erythematosus
15-5–15-8	Neonatal lupus erythematosus
15-9, 15-10	Discoid lupus erythematosus
15-11–15-14	Dermatomyositis
15-15–15-17	Scleroderma (progressive systemic sclerosis)
15-18, 15-19	Cutaneous expressions of rheumatic fever and rheumatoid arthritis
15-20, 15-21	Cutaneous expressions of polyarteritis nodosa
15-22	Cutaneous expressions of chronic granulomatous disease
15-23–15-25	Sarcoidosis
15-26	Cutaneous manifestations of Crohn's disease
15-27	Cutaneous manifestations of thalassemia major
15-28	Cutaneous manifestations of sickle cell anemia
15-29	Pyoderma gangrenosum
15-30–15-33	Kawasaki's disease
15-34, 15-35	Necrobiosis lipoidica
15-36, 15-37	Cutaneous effects of <i>Pseudomonas</i> sepsis
15-38, 15-39	Cutaneous effects of meningococemia
15-40, 15-41	Cutaneous effects of gonococemia
15-42	Cutaneous effects of endocarditis (Janeway lesions)
15-43, 15-44	Erythroderma with immunodeficiency
Section 16 Cutaneous Manifestations of HIV Infection Page 205	
Figures 16-1	Cutaneous manifestations of HIV infection (chronic varicella zoster infection)
16-2	Cutaneous manifestations of HIV infection (herpes zoster infection)
16-3	Cutaneous manifestations of HIV infection (scarring from herpes zoster)
16-4	Cutaneous manifestations of HIV infection (candidal paronychia and nail dystrophy)
16-5	Cutaneous manifestations of HIV infection (drug eruption)
16-6	Cutaneous manifestations of HIV infection (molluscum contagiosum)
16-7	Cutaneous manifestations of HIV infection (chronic herpetic gingivostomatitis)
16-8	Cutaneous manifestations of HIV infection (seborrheic dermatitis)

- 16-9 Cutaneous manifestations of HIV infection (leukocytoclastic vasculitis)
 16-10 Cutaneous manifestations of HIV infection (condyloma acuminata)

Section 17 Disorders of the Dermis (Infiltrates, Atrophies, and Nodules) Page 209

- Figures 17-1, 17-2 Morphea
 17-3 Morphea (linear, en bande)
 17-4 Morphea (en coupe de sabre)
 17-5, 17-6 Morphea
 17-7, 17-8 Generalized morphea
 17-9 Atrophoderma (Pasini-Pierini)
 17-10–17-13 Lichen sclerosus et atrophicus
 17-14 Balanitis xerotica obliterans
 17-15–17-17 Anetoderma (macular atrophy)
 17-18, 17-19 Striae distensae
 17-20, 17-21 Connective tissue nevus
 17-22, 17-23 Granuloma annulare
 17-24 Subcutaneous granuloma annulare (pseudorheumatoid nodule)
 17-25 Eruptive granuloma annulare
 17-26–17-29 Juvenile xanthogranuloma
 17-30, 17-31 Dermatofibroma
 17-32, 17-33 Granular cell tumor
 17-34, 17-35 Benign cephalic histiocytosis
 17-36–17-38 Keloids
 17-39 Fibrous tumor of infancy
 17-40, 17-41 Digital fibrous tumor of childhood
 17-42, 17-43 Infantile myofibromatosis
 17-44–17-47 Mastocytosis
 17-48, 17-49 Bullous mastocytosis (Diffuse cutaneous mastocytosis)
 17-50 Nevus lipomatosus superficialis
 17-51 Leiomyoma
 17-52, 17-53 Smooth muscle and pilar hamartoma
 17-54, 17-55 Lymphomatoid papulosis

Section 18 Drug Eruptions Page 225

- Figures 18-1–18-4 Drug eruptions (dermatitis medicamentosa)
 18-5–18-7 Fixed drug eruption
 18-8 Hypersensitivity syndrome
 18-9 Gingival hyperplasia from phenytoin
 18-10, 18-11 Iododerma and bromoderma
 18-12 Acute generalized exanthematous pustulosis (AGEP)

Section 19 Panniculopathies Page 231

- Figures 19-1–19-3 Subcutaneous fat necrosis of the newborn
 19-4 Sclerema neonatorum
 19-5, 19-6 Erythema nodosum
 19-7 Relapsing, febrile, nodular, nonsuppurative panniculitis (Weber-Christian syndrome)
 19-8, 19-9 Panniculitis from cold
 19-10, 19-11 Lipoatrophy (lipodystrophy)
 19-12 Acanthosis nigricans and lipoatrophy

Section 20 Vascular and Lymphatic Dysplasias Page 237

- Figures 20-1 Cutis marmorata
 20-2 Cutis marmorata telangiectatica congenita (phlebectasia congenita)
 20-3 Livedo reticularis
 20-4 Angioma serpiginosum
 20-5 Salmon patch
 20-6–20-8 Port-wine stain
 20-9, 20-10 Sturge-Weber syndrome

20-11–20-17	Hemangioma
20-18, 20-19	Hemangioma (ulcerated)
20-20	Disseminated hemangiomatosis
20-21, 20-22	PHACES Syndrome
20-23	Beard hemangioma
20-24, 20-25	Pyogenic granuloma
20-26, 20-27	Glomovenous malformation (Glomus tumor)
20-28, 20-29	Angiokeratoma (angiokeratoma of Mibelli)
20-30	Solitary angiokeratoma
20-31	Angiokeratoma circumscriptum
20-32	Fabry's disease (angiokeratoma corporis diffusum)
20-33	Spider angioma (nevus araneus)
20-34, 20-35	Hereditary hemorrhagic telangiectasia (Osler-Rendu-Weber syndrome)
20-36, 20-37	Klippel-Trénaunay-Weber syndrome
20-38	Milroy's disease
20-39–20-42	Lymphangioma
20-43	Cystic hygroma
20-44, 20-45	Vascular malformations
20-46, 20-47	Tufted angioma
20-48, 20-49	Kaposiform hemangioendothelioma
20-50	Unilateral nevoid telangiectasia

Section 21 Neoplastic Diseases Page 251

Figures 21-1, 21-2	Leukemia cutis
21-3	Hodgkin's disease
21-4	Chloroma
21-5, 21-6	Neuroblastoma, metastatic
21-7–21-12	Langerhans' cell histiocytosis
21-13, 21-14	Congenital self-healing reticulohistiocytosis (Hashimoto-Pritzker disease)
21-15, 21-16	Hypopigmented mycosis fungoides
21-17	Rosai-Dorfman disease (sinus histiocytosis with massive lymphadenopathy)
21-18, 21-19	Basal cell carcinoma
21-20, 21-21	Graft-versus host disease
21-22, 21-23	Hydroa vacciniforme-like cutaneous T-cell lymphoma (CTCL)

Section 22 Adnexal Dysplasias Page 259

Figures 22-1–22-4	Nevus sebaceus
22-5, 22-6	Syringoma
22-7	Clear cell hidradenoma
22-8, 22-9	Dermoid cyst
22-10	Eccrine poroma
22-11, 22-12	Pilomatricoma (benign calcifying epithelioma of Malherbe)
22-13	Pilomatricoma-calcified
22-14, 22-15	Epidermal cyst
22-16, 22-17	Trichoepithelioma
22-18	Eruptive vellus hair cysts
22-19, 22-20	Palmoplantar eccrine hidradenitis
22-21	Eccrine angiomatous hamartoma

Section 23 Benign and Malignant Pigmented Lesions Page 267

Figures 23-1	Ephelis
23-2	Lentigo
23-3, 23-4	Peutz-Jeghers syndrome
23-5	Multiple lentiginos syndrome
23-6	Nevocytic nevus (junction type)
23-7	Speckled lentiginous nevus (Nevus spilus)
23-8	Atypical nevus
23-9, 23-10	Compound nevus
23-11, 23-12	Intradermal nevus

23-13	Cockarde nevus
23-14, 23-15	Halo nevus
23-16, 23-17	Spitz nevus
23-18	Multiple and agminated Spitz nevi
23-19	Pigmented spindle cell nevus
23-20–23-23	Congenital melanocytic nevus
23-24, 23-25	Malignant melanoma
23-26	Dermal melanocytosis (mongolian spot)
23-27	Blue nevus
23-28	Nevus of Ota
23-29	Nevus of Ito
23-30, 23-31	Becker's nevus

Section 24 Miscellaneous Pigmentary Disorders Page 277

Figures 24-1, 24-2	Pigmentary mosaicism
24-3	Linear and whorled nevoid hypermelanosis
24-4	Nevus depigmentosus (achromicus)
24-5	Nevus anemicus
24-6	Carotenemia
24-7, 24-8	Waardenburg's syndrome
24-9, 24-10	Piebaldism
24-11	Albinism
24-12–24-15	Vitiligo
24-16	Chédiak-Higashi syndrome
24-17	Linea alba
24-18, 24-19	Postinflammatory hypopigmentation
24-20	Phakomatosis pigmentovascularis

Section 25 Artifacts Page 285

Figures 25-1–25-4	Child abuse
25-5–25-9	Factitial dermatitis
25-10	Cupping
25-11	Senna laxative induced blistering dermatitis
25-12	Pseudoainhum
25-13	Talon noir (black heel)
25-14, 25-15	Tattoos

Section 26 Disorders of Nails and Hair Page 291

Figures 26-1	Clubbed nails
26-2	Trachyonychia (twenty-nail dystrophy of childhood)
26-3	Traumatic onychodystrophy (Habit tic deformity)
26-4	Dystrophia unguis mediana canaliformis
26-5	Leukonychia totalis
26-6	Leukonychia striata
26-7	Onycholysis (drug-induced)
26-8	Discoloration of nail plates
26-9	Congenital ingrown toenail
26-10	Ingrown toenail
26-11	Beau's lines
26-12–26-15	Nail-patella syndrome
26-16, 26-17	Trichotillomania
26-18, 26-19	Traumatic alopecia
26-20–26-23	Alopecia areata
26-24	Alopecia universalis
26-25	Alopecia areata (recovered)
26-26	Temporal triangular alopecia
26-27	Uncombable hair syndrome
26-28, 26-29	Monilethrix
26-30	Trichorrhexis nodosa

26-31	Monilethrix and trichorrhexis nodosa (magnified appearance of hair shafts)
26-32	Pili torti
26-33, 26-34	Loose anagen syndrome
26-35, 26-36	Trichothiodystrophy
26-37	Nevoid hypertrichosis
26-38	Faun tail
26-39	Cutis verticis gyrata

Section 27 Miscellaneous Anomalies Page 303

Figures 27-1–27-5	Aplasia cutis congenita
27-6	Aplasia cutis congenital with hair collar sign and vascular stain
27-7, 27-8	Aplasia cutis congenita
27-9	Aplasia cutis congenital limited to legs and feet
27-10	Supernumerary digits
27-11	Amputation neuroma
27-12	Supernumerary nipple
27-13–27-15	Auricular tags
27-16	Dental sinus
27-17, 27-18	Branchial-cleft cysts
27-19	Thyroglossal cyst
27-20	Anomalies of umbilical maldevelopment
27-21, 27-22	Omphalomesenteric remnant
27-23	Umbilical granuloma
27-24	The appearance of the lips of suckling infants
27-25	Sucking blister
27-26	Geographic tongue
27-27	Fordyce's condition
27-28	Tyson's glands
27-29	Hyperhidrosis
27-30	Aquagenic wrinkling of the palms
27-31	Mucocele
27-32	Median raphe cyst of the scrotum
27-33	Infantile pyramidal perianal protrusion
27-34	Calcified heel stick nodule
27-35	Congenital calcified ear nodule
27-36, 27-37	Confluent and reticulated papillomatosis
27-38	Progressive macular hypomelanosis
27-39	Knuckle pads
27-40, 27-41	Nasal crease papules